

FIG. 1
PRIOR ART:
LEFT SIDE OF HEART: SAGITTAL SECTION

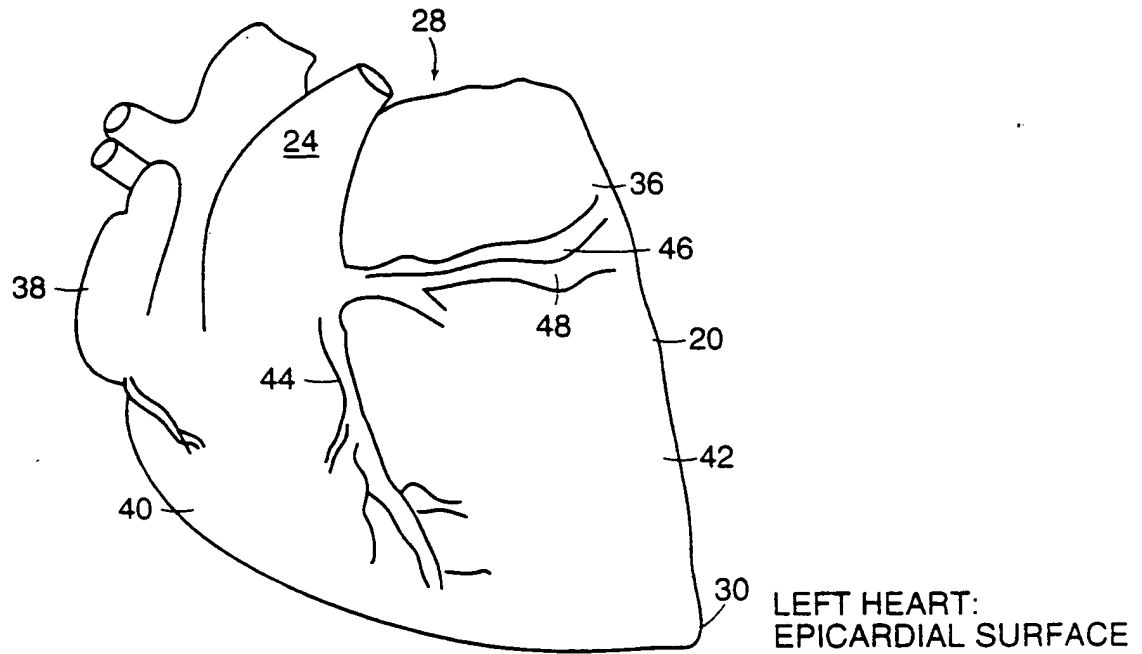

FIG. 2A

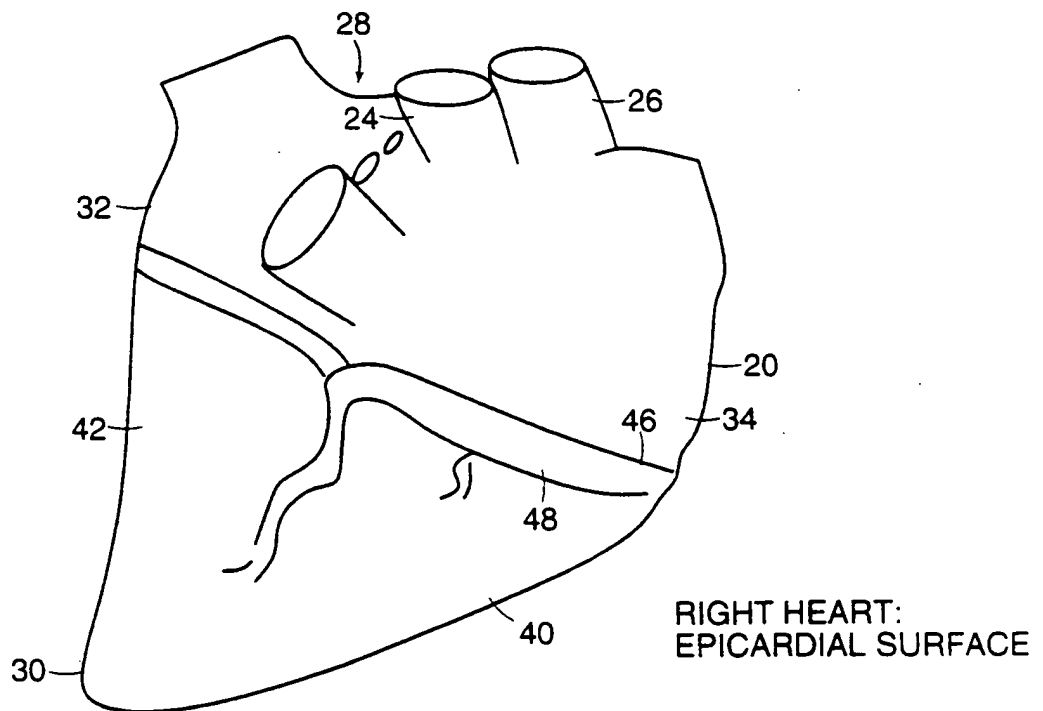

FIG. 2B









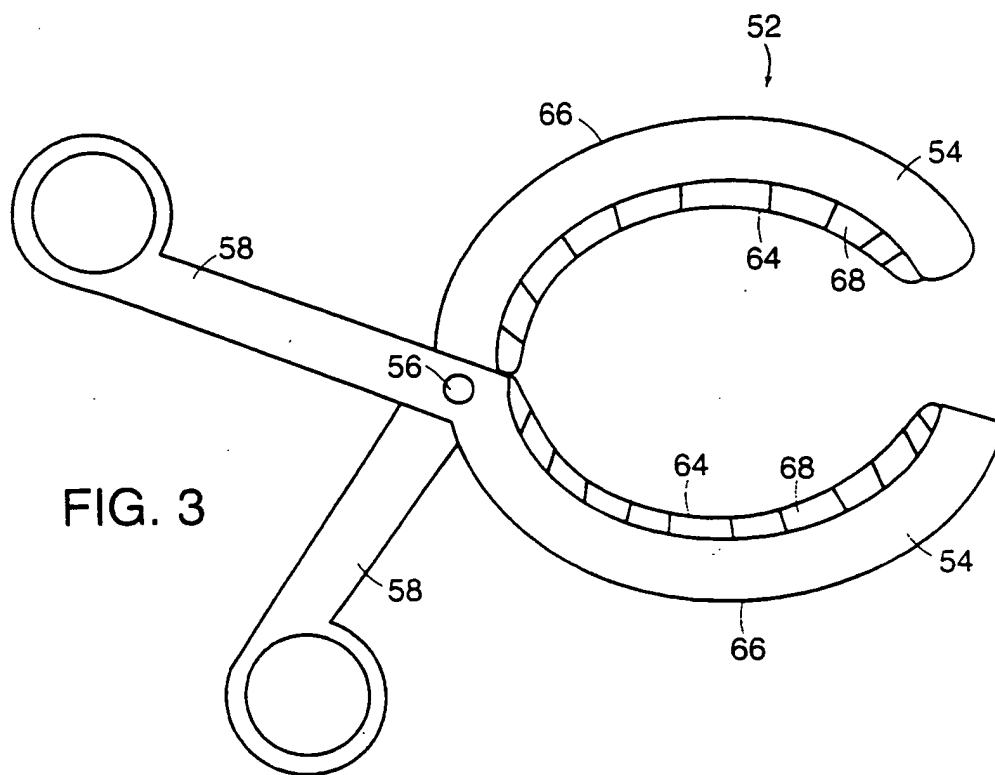

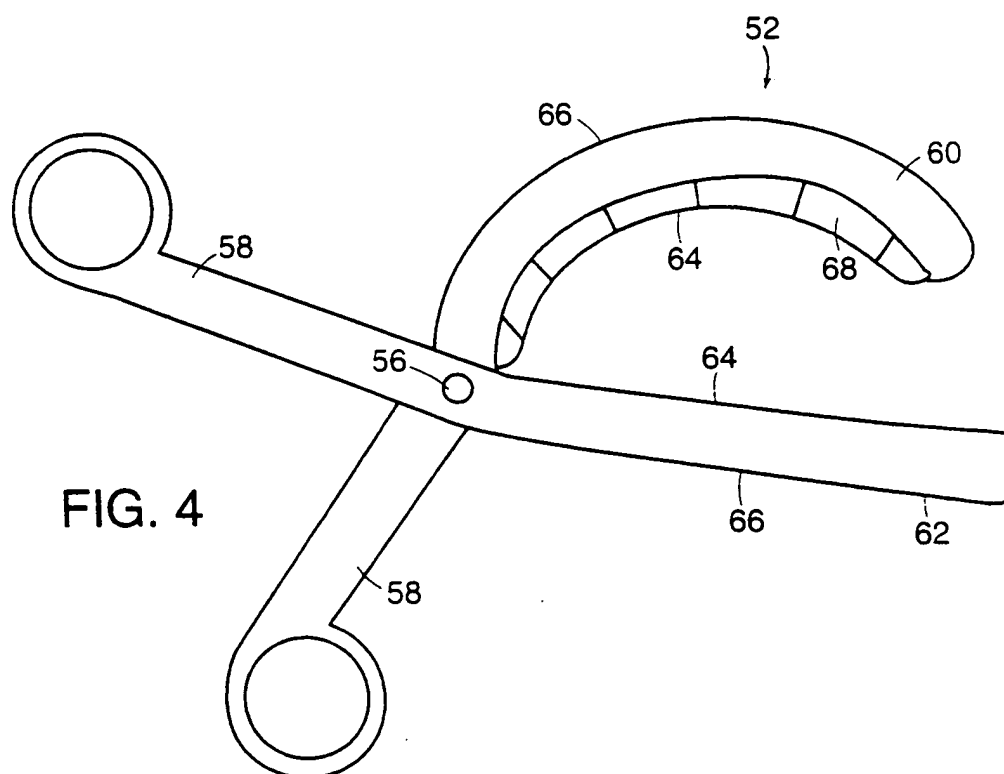

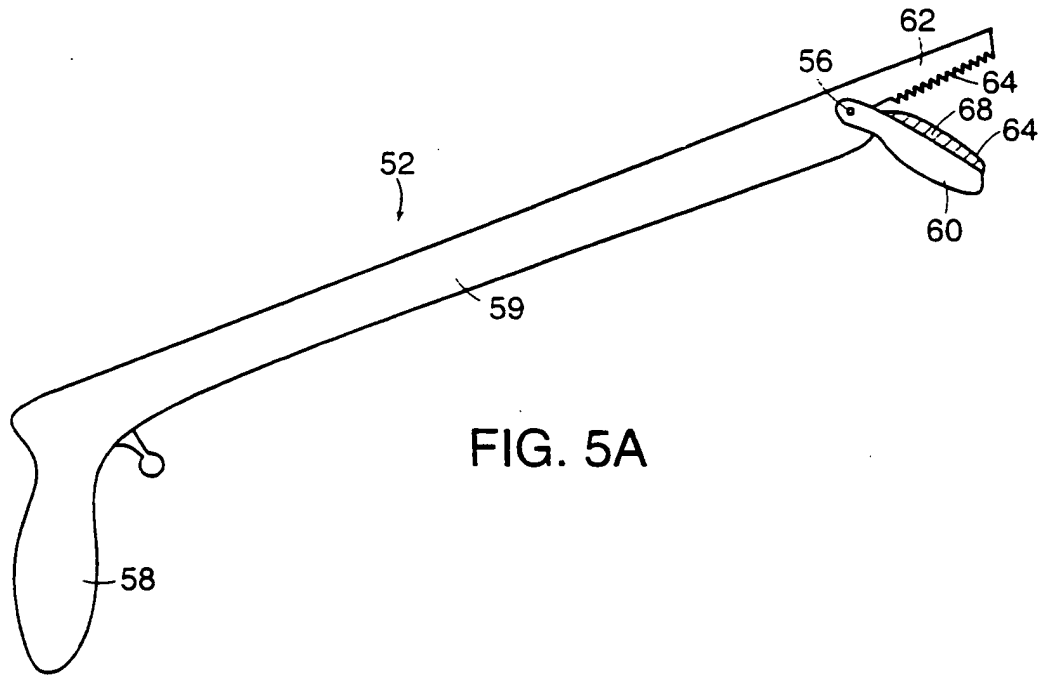

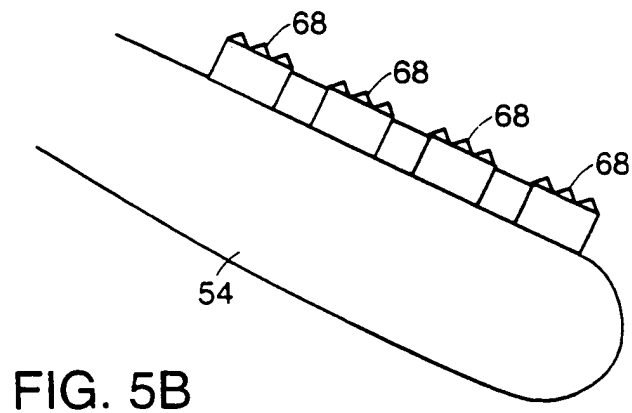

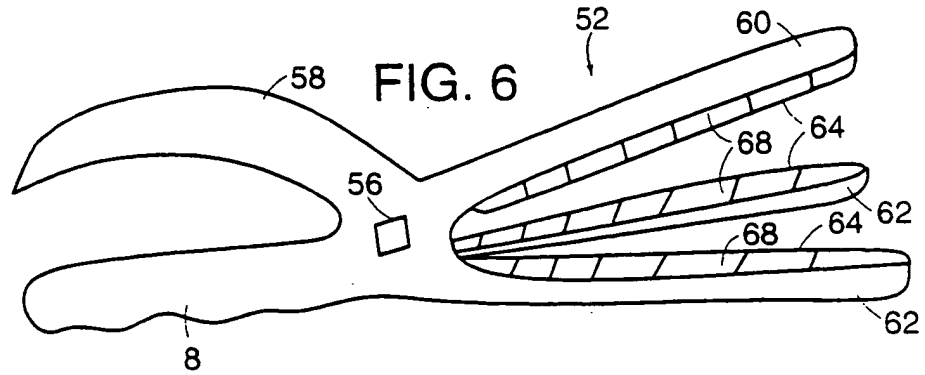

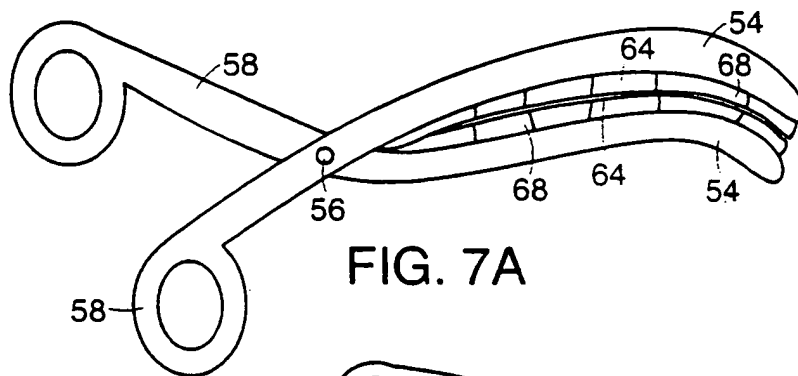

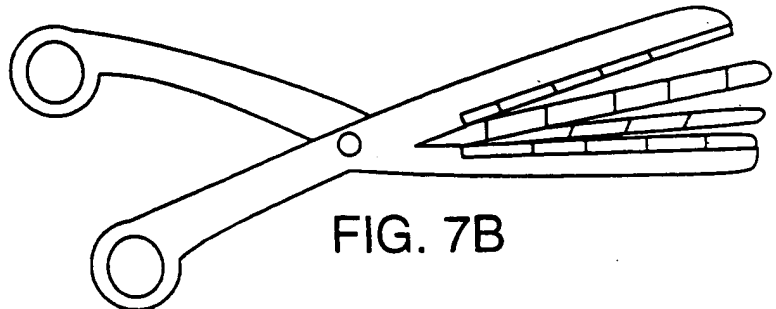

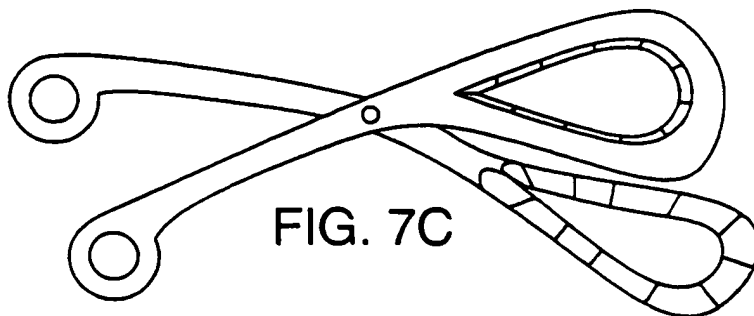

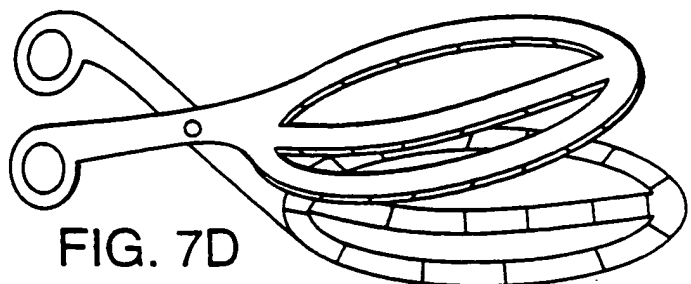

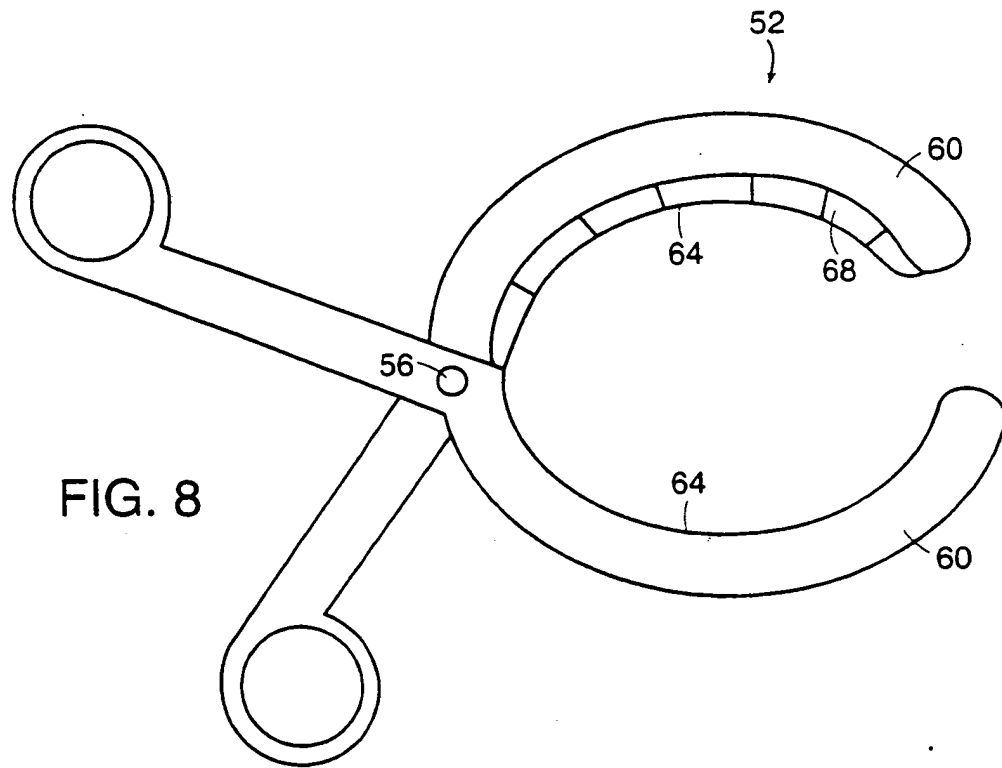

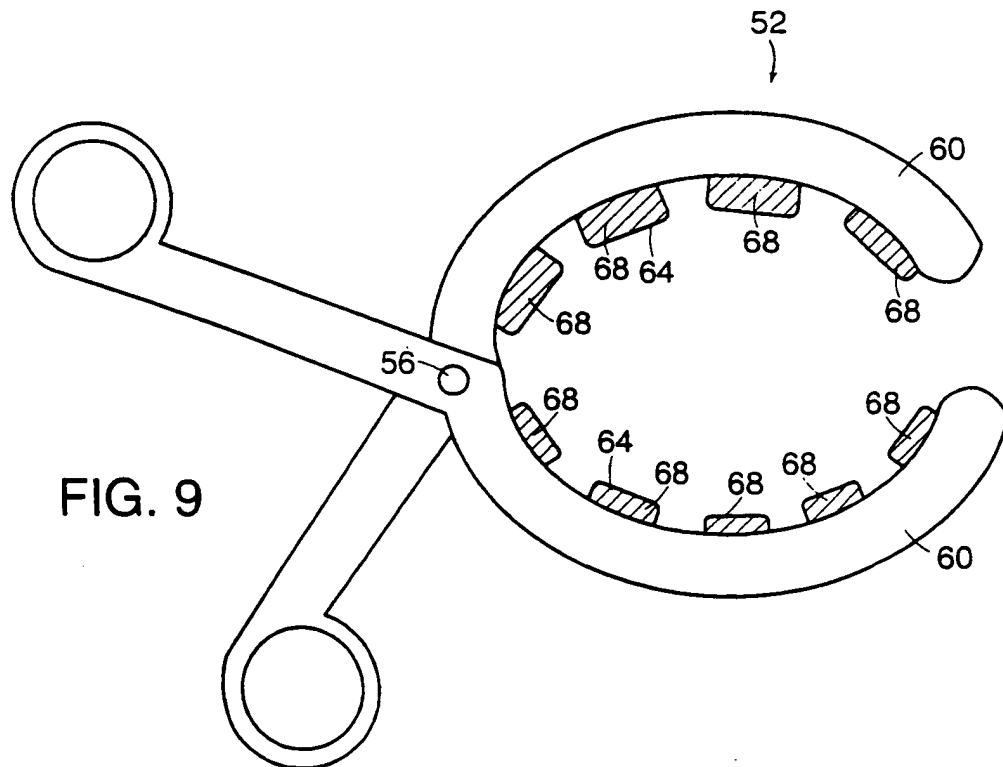

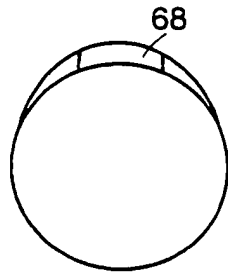

FIG. 10A

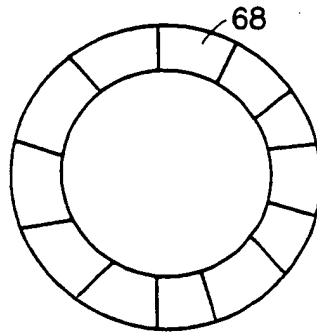

FIG. 10B

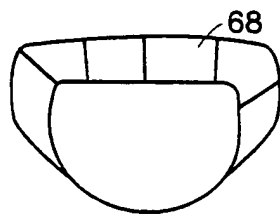

FIG. 10C

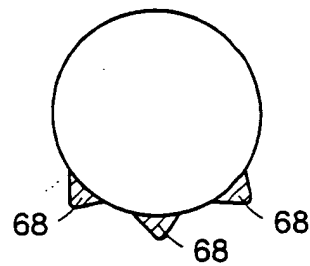

FIG. 10D

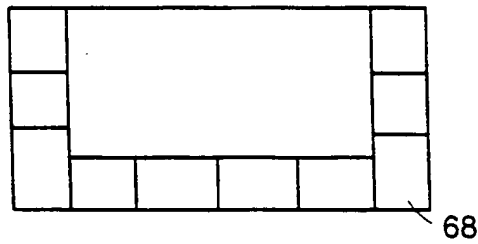

FIG. 10E

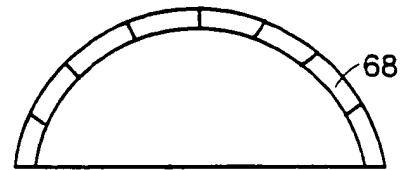

FIG. 10F

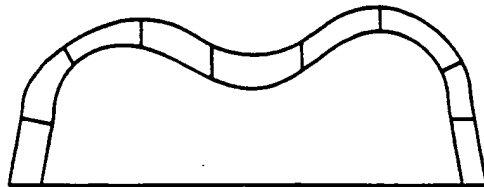

FIG. 10G

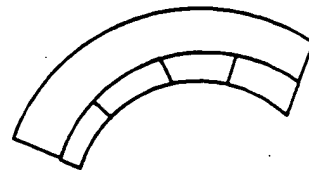

FIG. 10H



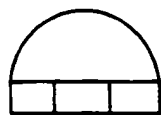

FIG. 10I

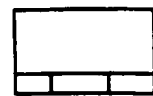

FIG. 10J

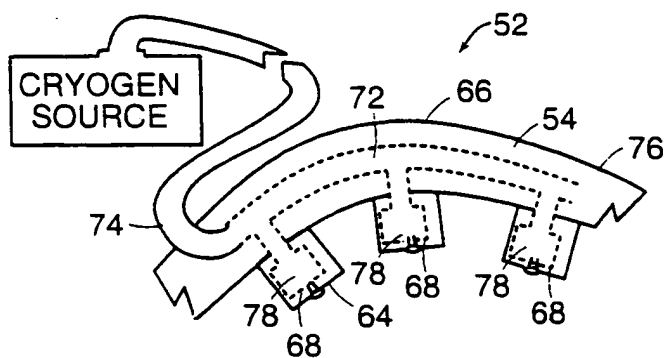

FIG. 11A

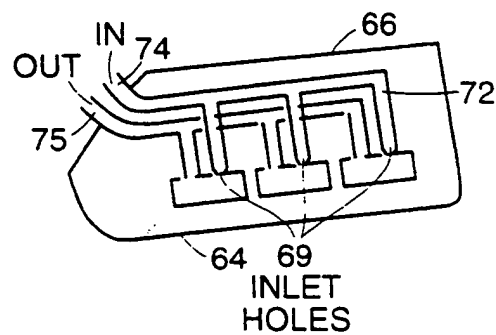

FIG. 11B

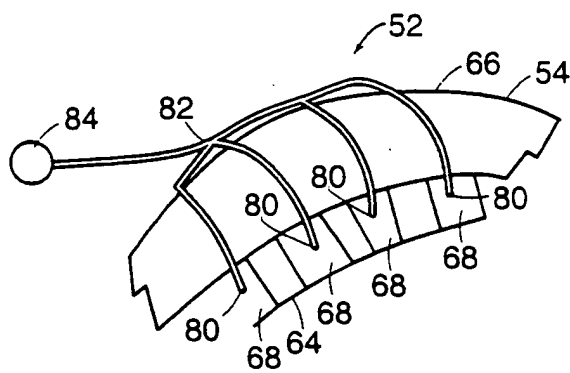

FIG. 12A

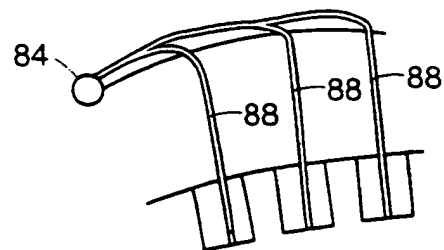

FIG. 12C

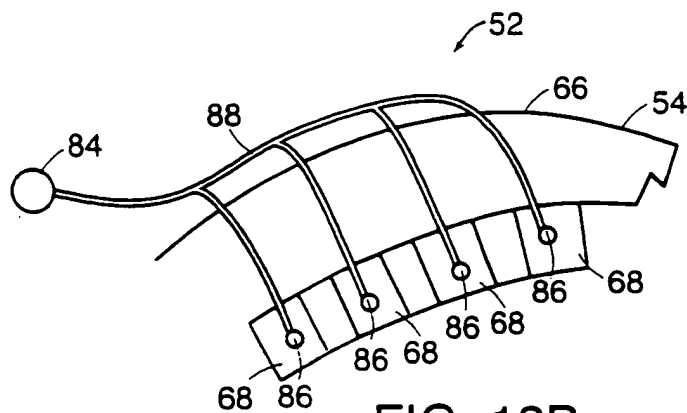

FIG. 12B

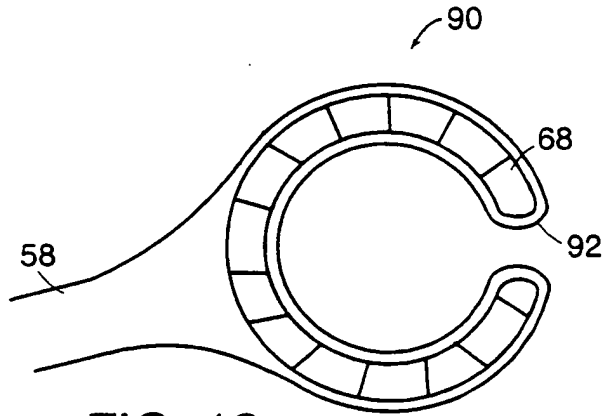

FIG. 13

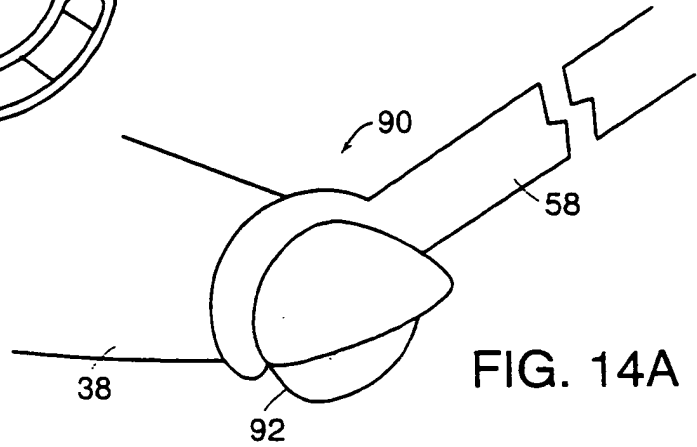

FIG. 14A

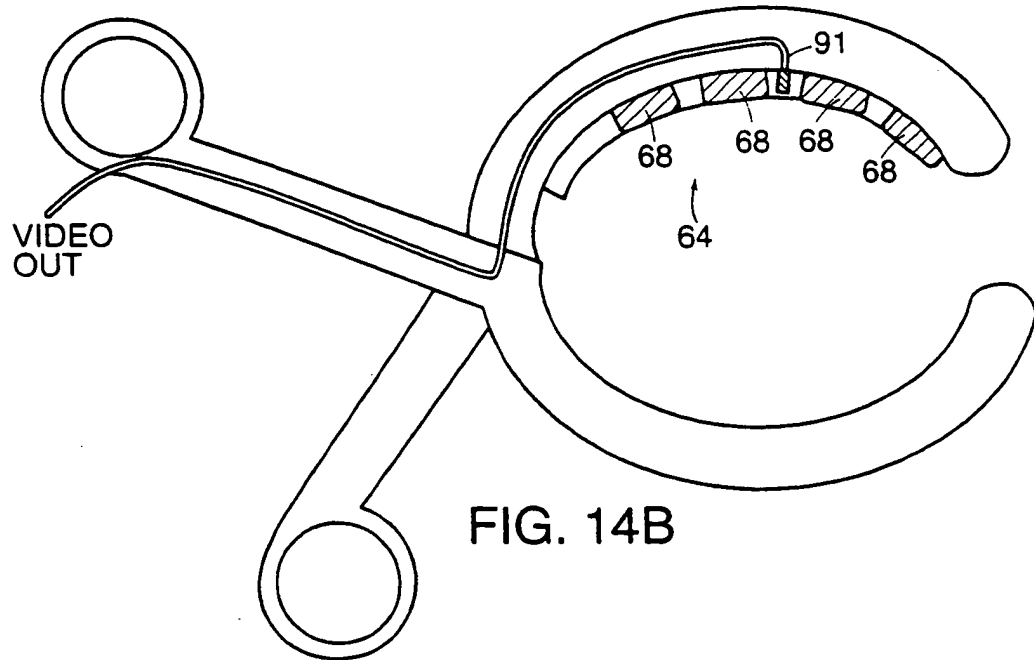

FIG. 14B

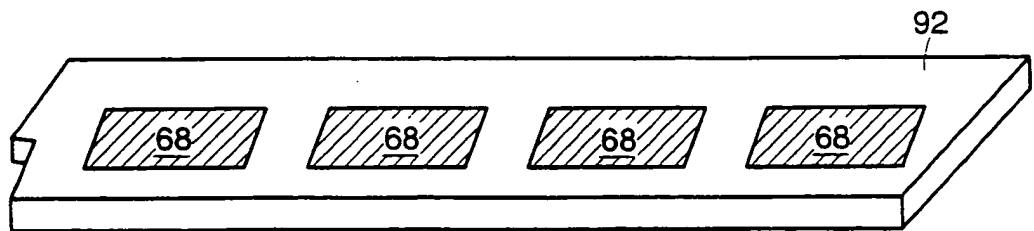

FIG. 15

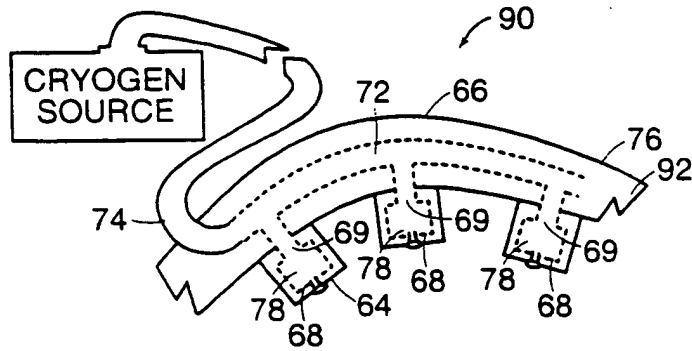

FIG. 16A

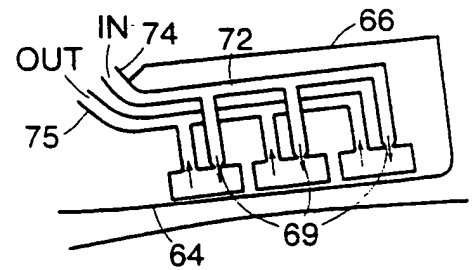

FIG. 16B

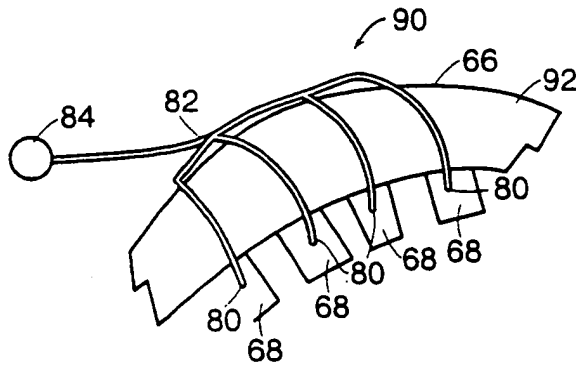

FIG. 17A

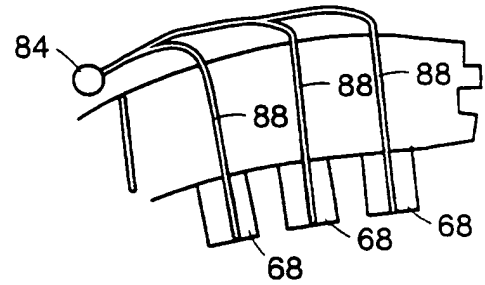

FIG. 17C

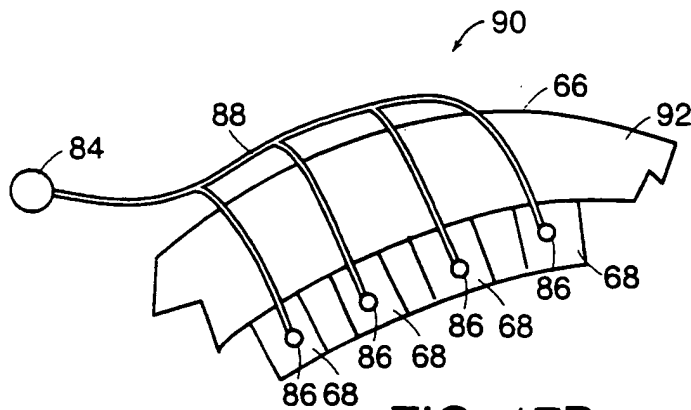

FIG. 17B

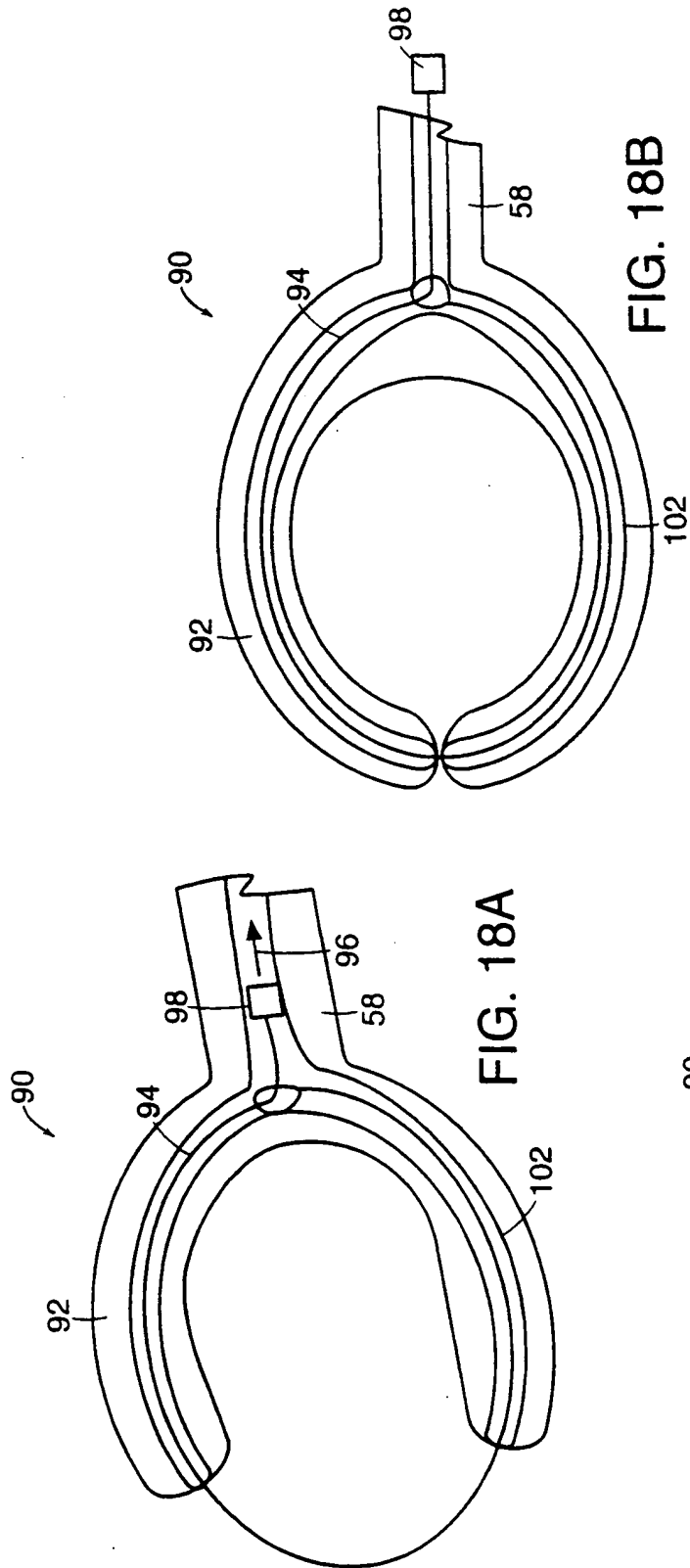

FIG. 18B

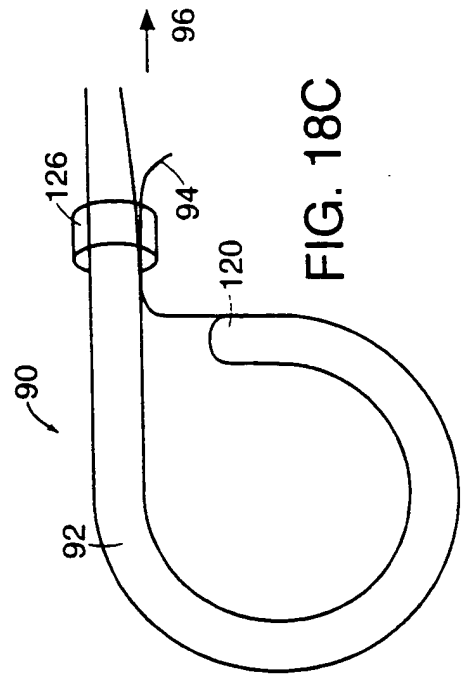

FIG. 18C

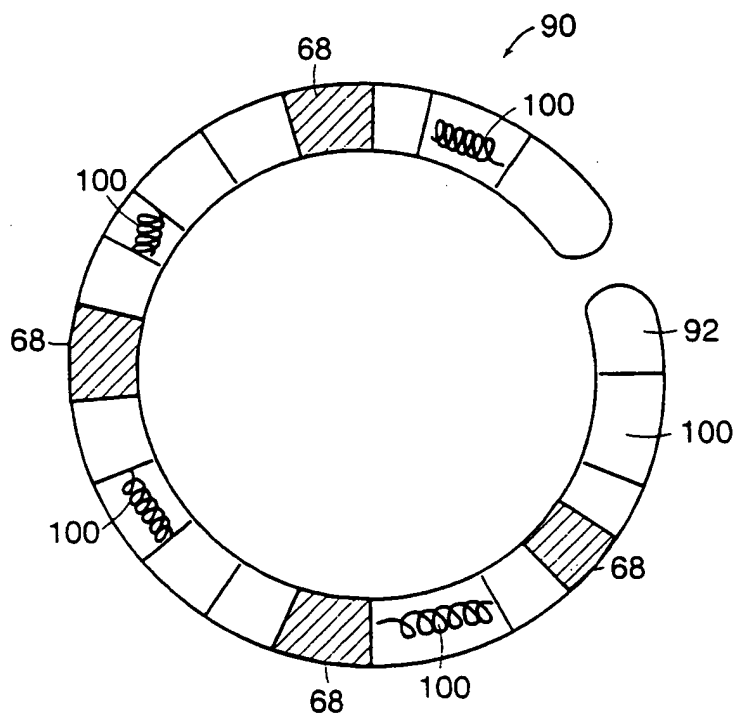

FIG. 20

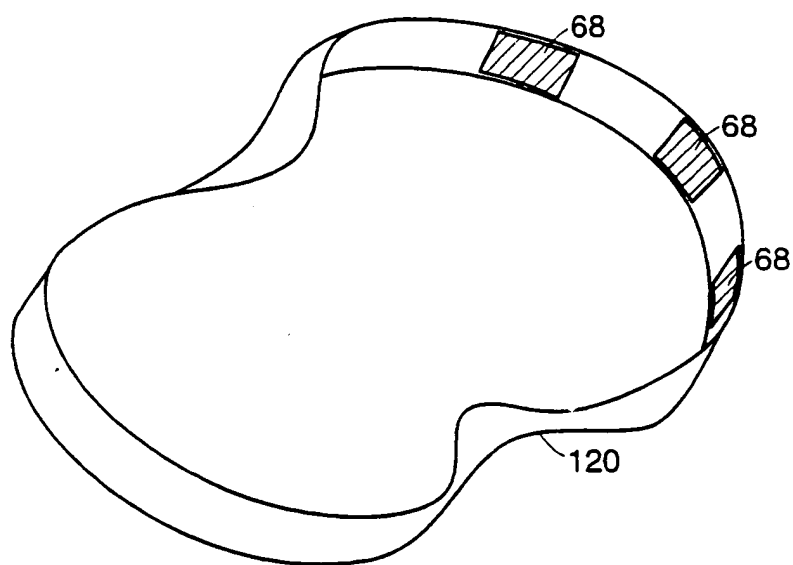

FIG. 19

